ATLAS OF SURGICAL ANATOMY OF THE HAND



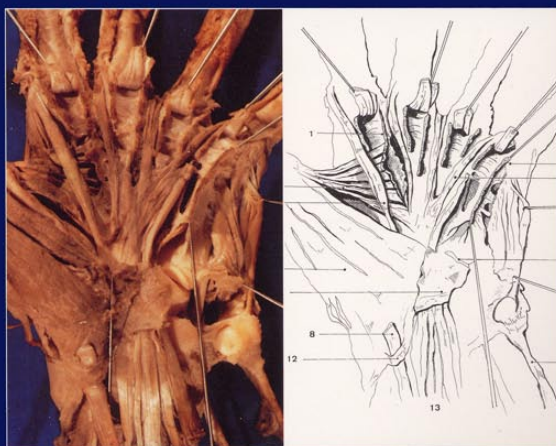

EDUARDO A. ZANCOLLI
ELBIO P. COZZI



CONTENTS

1	THE RETINACULUM CUTIS OF THE HAND	1
2	THE EXTENSOR APPARATUS OF THE FINGERS	137
3	THE INTRINSIC MUSCLES OF THE FINGERS	199
4	THE MUSCLES OF THE THUMB	263
5	THE FLEXOR TENDON SHEATHS OF THE FINGERS AND THE THUMB	327
6	INTEROSSEOUS MEMBRANE, CARPUS, AND TRAPEZIOMETACARPAL JOINT	413
	PART 1	
	<i>The Interosseous Membrane of the Forearm and the Interosseous Arteries</i>	414
	PART 2	
	<i>The Carpus</i>	416
	PART 3	
	<i>The Trapeziometacarpal Joint: Anatomy and Mechanics</i>	432
7	NERVES OF THE UPPER LIMB	563
	PART 1	
	<i>Nerve Repair</i>	564
	PART 2	
	<i>The Brachial Plexus: Funicular Topography of the Undivided Parts</i>	570
	PART 3	
	<i>The Peripheral Nerves: Funicular Topography of Nerve Zones</i>	577
	PART 4	
	<i>Nutrient Arteries</i>	589
	REFERENCES	731
	INDEX	739