Injuries to the Major Branches of Peripheral Nerves of the Forearm



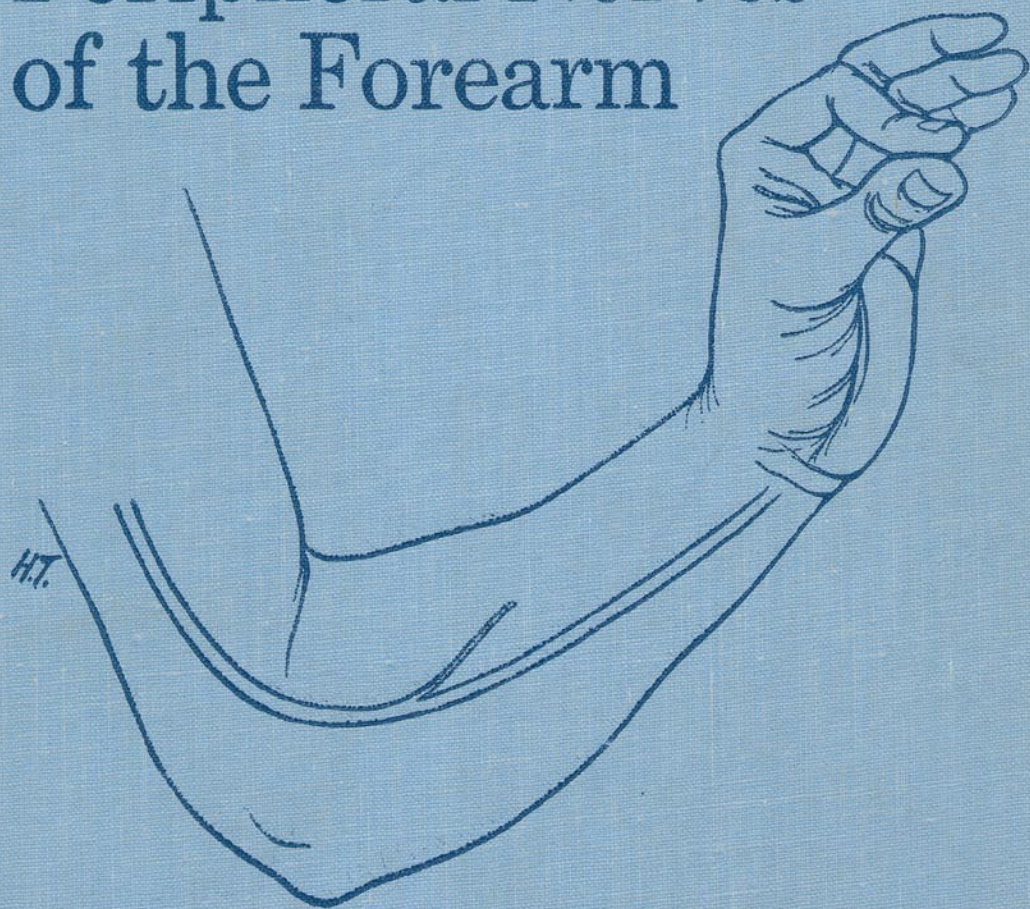

SPINNER

Second Edition

CONTENTS

Section I

HISTORICAL REVIEW	1
-------------------------	---

Section II

J. TINEL'S "FOURMILLEMENT" PAPER	7
The "Tingling" Sign in Peripheral Nerve Lesions	8
by J. Tinel (Translated by Dr. Emanuel B. Kaplan)	

Section III

DEVELOPMENT OF MODERN TECHNIQUE OF NERVE REPAIR	15
--	----

Section IV

CURRENT CONCEPT OF THE MANAGEMENT OF NERVE COMPRESSION LESIONS	25
---	----

Section V

FACTORS AFFECTING RETURN OF FUNCTION FOLLOWING NERVE INJURY	41
--	----

Section VI

CLINICAL APPLICATIONS OF ELECTRO- NEUROMYOGRAPHIC PROCEDURES TO NEURAL LESIONS OF THE FOREARM AND HAND	53
--	----

Section VII

THE INTERNERVOUS PLANES OF THE FOREARM	65
--	----

Section VIII

THE RADIAL NERVE	79
Anatomy	80
Significant Anatomical Variations and Clinical Applications.....	85
<i>The Bare Area of the Proximal Radius</i>	85
<i>The Arcade of Frohse</i>	89
<i>Isolated Spontaneous Paralysis of the Posterior Interosseous Nerve</i>	94
<i>Partial Posterior Interosseous Nerve Paralysis</i>	98
<i>Tardy Posterior Interosseous Nerve Palsy</i>	127
<i>Resistant Tennis Elbow Due to Posterior Interosseous Nerve Compression</i>	129
<i>Variations of the Posterior Interosseous Nerve and the Superficial Radial Nerve</i>	133
<i>Variations of the Muscles of the Radial Aspect of the Elbow</i>	142
<i>Froment-Rauber Nerve</i>	145
Operative Approach to the Radial Nerve.....	147

Section IX

THE MEDIAN NERVE	159
Anatomy	160
Significant Anatomical Variations and Clinical Applications.....	161
<i>Anterior Interosseous Nerve Syndrome</i>	162
<i>Gantzer's Muscle</i>	191
<i>Palmaris Profundus</i>	192
<i>Flexor Carpi Radialis Brevis</i>	192
<i>Pronator Syndrome</i>	192
<i>Carpal Tunnel Syndrome</i>	198
<i>The Thenar Motor Branch of the Median Nerve</i>	203
<i>High Division of the Median Nerve</i>	206
<i>Martin-Gruber Anastomosis</i>	210
<i>Accessory Motor Supply to the Flexor Superficialis</i>	211
<i>Median Palmar Cutaneous Nerve</i>	211
<i>Riche-Cannieu Anastomosis</i>	217
Operative Approach to the Median Nerve.....	217

Section X

THE ULNAR NERVE	229
Anatomy	230
Significant Anatomical Variations and Clinical Applications.....	232
<i>Cubital Tunnel</i>	232
<i>Arcade of Struthers</i>	234
<i>Anconeus Epitrochlearis</i>	240
<i>Ulnar Motor Nerve Variants</i>	241
<i>Sensory Variations of the Ulnar Nerve</i>	244